Smyrna Tıp Dergisi

The Role and Importance of Galectin-3 in Gastric Carcinoma Metastasis Galektin-3'ün Mide Karsinomu Metastazındaki Rolü ve Önemi

Melin Geçer¹, Nilsen Yıldırım Erdoğan², Nevra Dursun Kepkep³

- ¹ Bezmialem Foundation University, Faculty of Medicine Department of Medical Pathology, Istanbul, Turkey
- ² Department of Pathology, University of Health Sciences, Istanbul Bagcilar Health Application and Research Center, Istanbul, Turkey
- ³ Department of Pathology, University of Health Sciences, Başakşehir Cam and Sakura City Hospital, Istanbul, Turkey

Summary

Objective: Gastric cancer is the fourth most common malignant tumor worldwide and is the third common cause of cancer deaths. Despite the diagnostic and therapeutic advances in gastric carcinoma, the survival rate is very low. Targeted therapies have been developed to improve the response rate in these patients.

Material and Methods: HE stained slides of 60 gastrectomy materials from patients who were operated for gastric carcinoma were retrospectively examined. The tumor type, tumor depth, tumor size, grade, vascular invasion, inflammatory stromal response, surrounding lymph node metastasis, perinodal invasion, presence of perineural invasion were re-evaluated. The prevalence of staining was investigated.

Results: A slight increase was observed in the prevalence of Galectin-3 staining in cases with high pathological stage, vascular, perineural and perinodal invasion, and lymph node metastasis. It was found that as the severity of the inflammatory stromal response increased, the prevalence of Galectin-3 staining increased significantly. It was observed that well-differentiated tumors were stained slightly more commonly than less differentiated tumors

Conclusion: The increase in Galectin-3 expression has been found to be compatible with tumor aggressiveness. It was believed that the detection of Galectin-3 in early stage tumors can provide information about the approach to the tumor and can be used as a prognostic marker.

Key words: Galectin-3, gastric carcinoma, immuno-histochemistry.

Özet

Amaç: Gastrik kanser dünya çapında dördüncü en sık görülen malign tümör olup, kanser ölümlerinin üçüncü yaygın nedenidir. Gastrik karsinomdaki tanısal ve terapötik ilerlemelere rağmen sağ kalım oranı çok düşüktür. Bu hastalarda yanıt oranını iyileştirmek için hedefe yönelik tedaviler geliştirilmiştir.

Gereç ve Yöntem: Mide karsinomu nedeniyle opere edilmiş hastalara ait 60 gastrektomi materyalinin HE boyalı lamları; tümörün tipi, derinliği, büyüklüğü, evresi, vasküler invazyon, inflamatuar stromal yanıt, çevre lenf nodu metastazı, perinodal invazyon, perinöral invazyon varlığı açısından değerlendirildi. İmmüno-histokimyasal olarak boyanma yaygınlığı araştırıldı.

Bulgular: Tümörün patolojik evresi arttıkça vasküler, perinöral ve perinodal invazyon ve lenf nodu metastazı izlenen vakalarda galektin-3 boyanma yaygınlığında artış gözlenmiştir. İnflamatuar stromal yanıt şiddeti arttıkça galektin-3 boyanma yaygınlığı da istatistiksel olarak anlamlı bir şekilde artmıştır. İyi diferansiye tümörlerin az diferansiye tümörlere göre daha yaygın boyandığı görülmüştür.

Sonuç: Galektin-3 ekspresyonunun artışı tümör agresifliği ile uyumlu bulunmuştur. Erken dönem tümörlerde galektin-3'ün tespit edilmesi tümöre yaklaşım hakkında bilgi verebilir ve prognostik belirteç olarak kullanılabilir. **Anahtar kelimeler:** Gastrik karsinom, galektin-3, immüno-histokimya

Introduction

Gastric cancer ranks 4^{th} among all cancers (7.8% of cancers) and 2^{nd} in cancer-related death (9.7%) (1). The disease is observed in different

incidences in different regions and is closely related to nutritional habits. Unhealthy eating habits, chemical exposure, infectious agents (such as H. pylori) and genetic causes are associated with gastric cancer (1).

Kabul Tarihi: 26.02.2023

Smyrna Tıp Dergisi - 32 -

The prognosis of early stage gastric cancers is quite good. However gasric cancers are usually asymptomatic and delays are frequent in the diagnosis and unfortunately, approximately 65% of the patients are detected in the locally advanced or metastatic stage at the time of diagnosis (2). As in other types of cancer, this leads to poor prognostic outcomes and directly affects the patient's survival. The most common symptoms in gastric cancer can also be observed in gastritis and peptic ulcer disease, hence patients are diagnosed late stage even if they are symptomatic (3).

The galectins are a family of mediators that have crucial roles for the immune response and thus they have the capacity to regulate inflammatory processes. This regulatory impact can be both inflammatory and anti-inflammatory depending on the localization (4,5). Galectin-3 is an endogenous β -galactosidase-binding protein with intracellular and extracellular localization that belongs to the S-type lectin family. Its' main functions can be elaborated as cell growth, adhesion, proliferation, differentiation, migration, and apoptosis (4,5,6). Galectin-3 is an IgE binding protein, also known as CBP35, CBP30, MAC-2, RL-29, L-29, hL-31, IL-34, or LBP. It is a the β -galactoside-binding protein member of family that recognizes N-acetylglucosamine structures of various glycoconjugates (7,8,9,10). Galectin-3 is expressed in various diseases such as diabetes, cardiac diseases, neurodegenerative diseases, and tumor formation (11,12,13).

Galectin-3 is expressed by the tumor cells and may contribute to the aggressiveness, progression and metastasis of tumor tissue (14,15,16). These are called tumor derived galectins and deteriorate functions while the immune enhancing inflammation. Tumor-derived galectins have bipotential consequences on both tumor and immune cells (17). In a tumor tissue the most prevalent immune cells are macrophages, and they are called tumor-associated macrophages (TAMs) (18,19,20). In previous literature the increased number of tumor-associated macrophages has been interpreted as an indicator of poor prognosis. These macrophages secrete galectin-3 into and leverage tumor tissue progression as galectin-3 facilitates tumor angiogenesis by regulating vascular endothelial growth factor (21). At this stage it should be mentioned that macrophages are not the only galectin-3 expressing cells but this expression is also performed by tumor stroma. This secretion ratio may be in favor of tumor cells in the progressed neoplasms.

Galectin-3 is abundant in the cell surface and in biological fluids such as serum and urine. It is also secreted by tumor cells, tumor-associated macrophages and inflammatory cells which make it both a diagnostic and prognostic biomarker. Galectin-3 has been utilized as a biomarker to detect glioma tumorigenesis (22,23,24,25).

The expression of galectin-3 is up-regulated in many types of cancers and new therapeutic strategies may be designed to facilitate the use of galectins as biological response modifiers to either tumor cells or immune cells. In this study it was aimed to elucidate the role of galectin-3 expression in metastasis biology and its role in predicting tumor metastasis in gastric cancers (26,27).

Materials and Method

This is a retrospective study. Hematoxylin-eosinstained sections of 60 adenocarcinoma cases that were previously reported by pathology clinic were re-examined under light microscopy. The ethics committee approval has been granted on 22/12/2020 with protocol number 21/411. The study complied with the Declaration of Helsinki.

The sections were re-evaluated in terms of histological type, histological grade, stage, lymph node and distant metastasis, and vascular invasion. Grading was accomplished using the three values. TNM staging was re-evaluated according to American Joint Committee on Cancer (AJCC) 8th Edition. Histopathological tumor typing was based on the World Health Organization (WHO) and Lauren classifications.

adenocarcinoma representative colon А containing the transition of the adjacent normal mucosa-tumor tissue block from each tumor for immune-histochemical analysis have been chosen. Immune-histochemical study was also performed on one metastatic lymph node and distant metastasis section in all metastatic cases. We have utilized 4 µm section from each formalin-fixed, paraffin-embedded tissue block and mounted on to positively charged slides. The slides were stained with Galectin-3 (NCL-Gal3 Clone: 9C4) mice monoclonal antibody (Novo Castra Laboratories) with the streptavidin-avidin-biotin method. The immune-histochemical stained

Smyrna Tıp Dergisi - 33 –

sections were examined and scored by two different pathologists with light microscopy.

Both staining intensity and staining percentage were assessed for Galectin-3 in the center and invasive margin of the tumor, in the metastatic focus in the lymph node, and distant metastatic focus. According to the staining intensity, negative staining was evaluated as Category 0, mild staining as Category 1, moderate staining as Category 2 and strong staining as Category 3. The percentage of staining was evaluated as the ratio of the stained area to the total tumor area.

SPSS (Statistical Package for the Social Sciences) Windows 10.0 Software package was used for statistical analyses. Student's t-test, Mann Whitney U test, and Kruskal-Wallis test were utilized for comparisons. Pearson test was performed for correlation analysis. P-level less than 0.05 was considered statistically significant.

Results

The the mean age of patients with gastric tumor was 62.5 years (min:29 max:96). Of the patients, 42 (70%) were male and 18 (30%) were female. In the reconstructed microscopic examination; 40 tubular and tubulopapillary carcinomas, 16 signet ring cell carcinomas and 4 mucinous carcinomas have been observed.

Galectin-3 staining status has been segmented to three groups as 0-1, 2-3 and 4. In the immunohistochemical examination, Galectin-3 expression was found to be more significant in tubular carcinomas than in signet ring cell carcinomas (Figure 1), (Figure 2).

Figure 1. Galectin-3 expression in the score 2 group in signet ring cell carcinoma

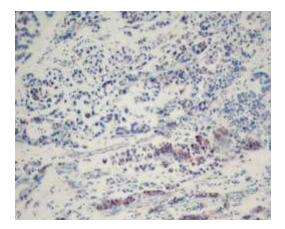

Figure 2. Galectin-3 and score 4 staining in moderately differentiated tubular carcinoma.

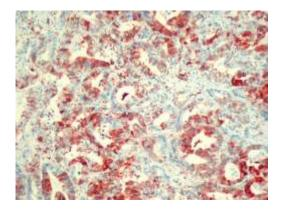

The mean prevalence of Galectin-3 staining in signet ring cell carcinoma cases was 1.44 and 9 cases showed little or no Galectin-3 staining, 10 cases showed moderate Galectin-3 staining and 1 case presented strong staining positivity. When Galectin-3 expression of tubular the adenocarcinoma and signet ring cell adenocarcinoma was examined, it was found that tubular carcinomas denoted higher Galectin-3 expression (p=0.005) (Figure 3).

Figure 3. Galectin – 3 expression in the score 2+3 group in well-differentiated tubulo-papillary carcinoma

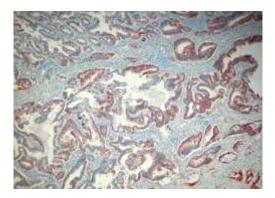

Inflammatory stromal response was evaluated in 3 groups as mild, moderate and severe. Twenty (33.9%) subjects had mild, 30 (50.8%) subjects moderate and 9 (15.3%) subjects had severe inflammatory stromal response.

In terms of scoring; 57.9% (n=11) of cases with mild inflammatory stromal response, 26.3% (n=5) of cases with moderate inflammatory stromal response, and 15.8% of cases with severe inflammatory stromal response (n=3) had Galectin-3 staining of 0-1. In addition, 28.1% (n=9) of cases with mild inflammatory stromal

Smyrna Tıp Dergisi - 34 –

response, 62.5% (n=20) of cases with moderate inflammatory stromal response, 9% of cases with severe inflammatory stromal response had Galectin-3 staining of 2-3. Among cases with mild infiltration, no Galectin-3 staining of 4 has been observed. Galectin-3 staining was found to be 4 in 62.5% (n=5) of cases with moderate inflammatory stromal response and 37.5% (n=3) of cases with severe inflammatory stromal response. In this study, Galectin-3 staining correlated with the inflammatory stromal response (p=0.012), (Figure 4).

Figure 4. More than 50% staining with Galectin-3 in moderately differentiated tubular carcinoma with pronounced inflammatory stromal response

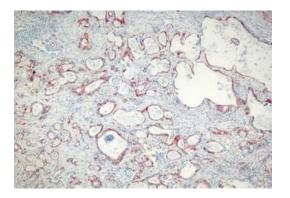

According to the Lauren classification, 73.3% (n=44) of the cases were intestinal type and 26.7% (n=16) were diffuse type. In 57.9% (n=11) of the cases in the intestinal type group and 42.1% (n=8) of the cases in diffuse type had Galectin-3 score of 0-1. Additionally, 75.8% (n=25) of the cases in the intestinal type group and 24.2% (n=8) of the cases in diffuse type had Galectin-3 score of 2-3. Finally, 100% (n=8) of the cases in the intestinal type and had Galectin-3 score of 4. No staining matching Galectin-3 score of 4 was detected in any of the cases matching the diffuse type. A statistically significant correlation was found between the Lauren classification and the prevalence of Galectin-3 staining (p=0.005). Galectin-3 staining was not found statistically significant in gastric tumors showing vascular, perinodal, perineural and lymph node infiltration compared to gastric tumors without infiltration.

Discussion

Galectin-3 is a carbohydrate-binding protein that belongs to the S-type lectin group and has an affinity for β -galactoside sugars. Disorders on the cell surface or in glycoproteins to which galectin3 is bound, such as mucins, play an important role in carcinogenesis in the gastrointestinal system (22). Increased galectin-3 levels have been reported in some neoplasms and this finding has been suggested to relate to disorders of cell growth, transformation, and metastasis (23). Although the biological functions of galectin-3 have not been fully elaborated, it has been found to induce tumor progression and metastasis by means of carbohydrate-mediated homotypic aggregation and inhibition of apoptosis (4,5).

Most colorectal adenocarcinomas develop on the basis of adenomas, rather than de novo development (27). Furthermore, only part of the cells in a tumor possesses metastatic phenotype and a heterogeneous cell population is formed within a tumor. Considering this, a score encompassing the whole tumor area may not reflect the actual galectin-3 expression. As a result, overall galectin-3 expression detected in a tumor did not show a significant correlation to its metastatic capacity, while an expression in the invasive component showed a positive correlation to the presence of metastases. This was considered to be a result of a heterogeneous population within the tumor (28).

In early stages of galectin research, promising data have been published by various investigators. Iramura and Lee have reported in separate studies that there existed a direct relation between galectin-3 expression and tumor stage (29,30). Similarly, Schoeppner et al. showed that galectin-3 expression was increased in proportion to an increase in stage and was correlated with reduced survival (31). hence. studies on some malignancies other than colorectal carcinomas have reported opposite results. Lotan et al. showed in gastric carcinomas (32) and Vandenbrule et al. showed in ovarian carcinomas (33) that metastatic properties and the clinical course did not correlate to galectin-3 levels. Unlike the studies on colon carcinomas, Lotz et al. found that reduced galectin 3 expressions were associated with tumor progression (34). The cases having no metastasis in the resection material (stage I and II) were included in the group with vascular invasion in the metastatic process to form a separate case group. When this group separately analyzed, a more significant relationship between galectin-3 and metastasis was observed.

The vascular invasion is taken as a single parameter. The significant relationship of vascular

invasion with tumor invasion and galectin scores could be explained by an increased cell population able to invade vessels during the metastatic process. This significant relationship, however, also suggests a role of Galectin-3 in the heterotypic-homotypic aggregation of tumor cells and thrombocytes during the entry into the vessel lumen and tumor embolization (35).

In another study (36), of 64 primary gastric cancer tissues and 10 normal gastric mucosa, a positive expression was observed in 85.9% of gastric tumor cases; and 46% of cases showed strong nuclear immunoreactivity. Serum Galectin-3 represents a potential diagnostic marker for patients with gastric carcinoma in determining the individual prognosis of these patients.

The enhancement of immunoreactivity was different in various histopathological subtypes in cancerous tissues. Significantly stronger expression of Galectin-3 was observed in gastric tumor tissues and they concluded that Galectin-3 may be a useful tumor marker for gastric carcinomas in terms of tumor metastasis, proliferation, cancer progression and tumor cell adhesion.

A strikingly diffuse staining in the tubular/tubulepapillary tumor group was found, which is one of the histological types of WHO classification, compared to the signet ring cell tumor group, and the result was statistically significant (p=0.005). This value was also supported by the detection of more widespread staining in the intestinal type compared to diffuse type tumors in the comparison made by considering the Lauren classification histological types, and this result was among the statistically significant results in the study (p=0.005). As the severity of the inflammatory stromal response increased, the prevalence of Galectin-3 staining increased statistically significantly (p=0.050).

Conclusion

Elevated Galectin-3 expression in various cancers was found to be compatible with tumor aggressiveness observed in gastric carcinomas. It was believed that the detection of Galectin-3 in early stage gastric tumors can provide information about the approach to the tumor and can be utilized as a prognostic marker. *Funding:* There is no specific funding related to this research.

<u>Editorial Support:</u> QA Executive Consultancy has conducted the editorial support of this article, Ozan Batigun MD, MBA, in 2022. www.QAexeutiveconsultancy.com

<u>Competing interests:</u> The authors declare that they have no competing interests.

Ethical Declaration: The ethics committee approval has been granted on 22/12/2020 with protocol number 21/411. The study complied with the Declaration of Helsinki and informed consent has been obtained from all participants.

References

- 1. Lochhead P, El-Omar EM. Gastric cancer. Br Med Bull 2008;85:87-100.
- 2. Ock CY, Oh DY, Lee J, et al. Weight loss at the first month of palliative chemotherapy predicts survival outcomes in patients with advanced gastric cancer. Gastric Cancer 2015:8.
- 3. van der Post RS, Vogelaar IP, Carneiro F, et al. Hereditary diffuse gastric cancer: updated clinical guidelines with an emphasis on germline CDH1 mutation carriers. Journal of Medical Genetics 2015;52(6):361-74.
- Sciacchitano S, Lavra L, Morgante A, et al. Galectin-3: One Molecule for an Alphabet of Diseases, from A to Z. Int J Mol Sci 2018;26;19(2):379.
- 5. Hara A, Niwa M, Noguchi K, et al. Galectin-3 as a Next-Generation Biomarker for Detecting Early Stage of Various Diseases. Biomolecules 2020;10(3):389.
- Tuğçe Cay. Immunhistochemical expression of galectin-3 in cancer: a review of the literature. Turk Patoloji Derg 2012:28(1):1-10.
- Boscher C, Zheng YZ, Lakshminarayan R, et al. Galectin-3 protein regulates mobility of Ncadherin and GM1 ganglioside at cell-cell junctions of mammary carcinoma cells. J Biol Chem 2012;21;287(39):32940-52.
- 8. Yang RY, Liu FT. Galectins in cell growth and apopitosis. Cell Sci. 2003;60(2):267-76.
- 9. Funasaka T, Avraham Raz A, Nangia-Makker P. Galectin-3 in angiogenesis and metastasis. Glycobiology 2014;24(10):886-9.
- 10. Castells A, Rustgi AK. Chapter 5, Tumor invasion and metastasis, section one, principles of oncogenesis in gastrointestinal cancers. A Companion to Sleisenger & Fordtran's GI and Liver Disease Ed: Rustgi AK. 1st ed. Saunders Published January 2003.
- 11. Tan KCB, Cheung CL, Lee ACH, Lam JKY, Wong Y, Shiu SWM. Galectin-3 is independently associated with progression of

nephropathy in type 2 diabetes mellitus. Diabetologia 2018;61:1212-9.

- 12. Alam ML, Katz R, Bellovich KA, Bhat ZY, Brosius FC, de Boer IH, et al. Soluble ST2 and Galectin-3 and Progression of CKD. Kidney Int Rep 2019;4:103-11.
- 13. Gopal DM, Ayalon N, Wang YC, Siwik D, Sverdlov A, Donohue C, et al. Galectin-3 is associated with stage B metabolic heart disease and pulmonary hypertension in young obese patients. J Am Heart Assoc 2019;8:e011100.
- 14. Dimitro CJ. Galectin-binding O-glycosylations as regulators of malignancy. Cancer Res 2015;75:3195-202.
- 15. Grioen A, Thijssen VL. Galectins in tumor angiogenesis. Ann Transl Med 2014;2:90.
- Kaltner H, Toegel S, Caballero GG, Manning JC, Ledeen RW, Gabius HJ. Galectins: Their network and roles in immunity/tumor growth control. Histochem Cell Biol 2017;147:239-56.
- 17. Chou FC, Chen HY, Kuo CC, Sytwu HK. Role of galectins in tumors and in clinical immunotherapy. Int J Mol Sci 2018;19:430.
- Dings RPM, Miller MC, Grin RJ, Mayo KH. Galectins as molecular targets for therapeutic intervention. Int J Mol Sci 2018;19:905.
- 19. Sawa-Wejksza K, Kandefer-Szersze NM. Tumor-Associated Macrophages as Target for Antitumor Therapy. Arch Immunol Ther Exp 2018;66:97-111.
- 20. Lee C, Jeong H, Bae Y, Shin K, Kang S, Kim H, et al. Targeting of M2-like tumor-associated macrophages with a melittin-based pro-apoptotic peptide. J Immunother Cancer 2019;7:1-14.
- 21. Machado CML, Andrade LNS, Teixeira VR, Costa FF, Melo CM, dos Santos SN, et al. Galectin-3 disruption impaired tumoral angiogenesis by reducing VEGF secretion from TGF 1-induced macrophages. Cancer Med 2014;3:201-14.
- 22. Song L, Tang JW, Owusu L, Sun MZ, Wu J, Zhang J. Galectin-3 in cancer. Clin Chim Acta 2014;431: 185-91.
- Fortuna-Costa A, Gomes AM, Kozlowski EO, Stelling MP, Pavão MSG. Extracellular galectin-3 in tumor progression and metastasis. Front Oncol 2014;4:138.
- Funasaka T, Raz A, Nangia-Makker P. Galectin-3 in angiogenesis and metastasis. Glycobiology 2014; 24:886-91.
- 25. Xin M, Dong XW, Guo XL. Role of the interaction between galectin-3 and cell adhesion molecules in cancer metastasis. Biomed Pharmacother 2015;69:179-85.
- Dubé-Delarosbil C, St-Pierre Y. The emerging role of galectins in high-fatality cancers. Cell Mol Life Sci 2018;75:1215-26.

- 27. Wdowiak K, Francuz T, Gallego-Colon E, Ruiz-Agamez N, Kubeczko M, Grochoła I, et al. Galectin targeted therapy in oncology: Current knowledge and perspectives. Int J Mol Sci 2018;19:210.
- Ruvolo PP. Galectin 3 as a guardian of the tumor microenvironment. Biochim Biophys Acta Mol Cell Res 2016;1863:427-37.
- 29. Irimura T, Matsushita Y, Sutton RC, et al. Increased content of an endogenous lactose binding lectin in human colorecral carcinoma progressed to metastatic stage. Cancer Res 1991;5:387-93.
- 30. Lee EC, Woo HJ, Korzelius CA, Steele GE, Mercurio AM. Carbohydrate-binding protein 35 is the major cell-surface laminin-binding protein in colon carcinoma. Arch Surg 1991;126:1496-502.
- 31. Schoeppner HL, Raz A, Ho SB, Braselier RS. Expression of an endogenous galactose-binding lectin correlates with neoplastic progression in the colon. Cancer 1995;15;75(12):2818-26.
- 32. Lotan R, Ito H, Yasui W, Yokozaki H, Lotan D, Tuhara E. Expression of 31 kDa lactose binding lectin in normal and metastatic gastric carcinomas. Int J Cancer 1994;56:474-80.
- 33. Van Den Brule FA, Berchuck A, Bast RC, Liu FT, Gillet C, Sobel ME, Castronovo V. Differential expression of the 67-Kd laminin receptor and 31-kD human laminin-binding protein human ovarian carcinomas. Eur J Cancer 1994;30A:1096-9.
- 34. Lotz MM, Andrews CW, Korzelius CA, et al. Decreased expression of Mac-2 (carbonhydrate binding protein 35) and loss fo its nuclear localization are associated with the neoplastic progression of colon carcinoma. Proc Natl Acad Sci USA 1993;90:3466-70.
- 35. Chun-sheng C, Wei-guo D, He-sheng L et al. Expression of galectin-3 in gastric carcinoma and its significance. Chinese Journal of Cancer Research 2014;16:176-81.
- 36. Jaffer AA, Jeannelyn SE, Qiongrong C et al. Galectin-3 expression is prognostic in diffuse type gastric adenocarcinoma, confers aggressive phenotype, and can be targeted by YAP1/BET inhibitors. British Journal of Cancer 2018;118:52-61.

Corresponding Author

Melin Ozgun Gecer, MD Bezmialem Foundation University Faculty of Medicine Department of Medical Pathology E-mail: m.gecer85@gmail.com

Tel: +90.5325250470